



Mostafa EL HAJJAM

Pascal LACOMBE

Homme de 56 ans

Sepsis prothétique coxo-fémoral droit

Démontage de la PTH

Antibiothérapie parentérale pendant 45 jours

→ Mise en place d'un PICC Line

Démontage PTH droite

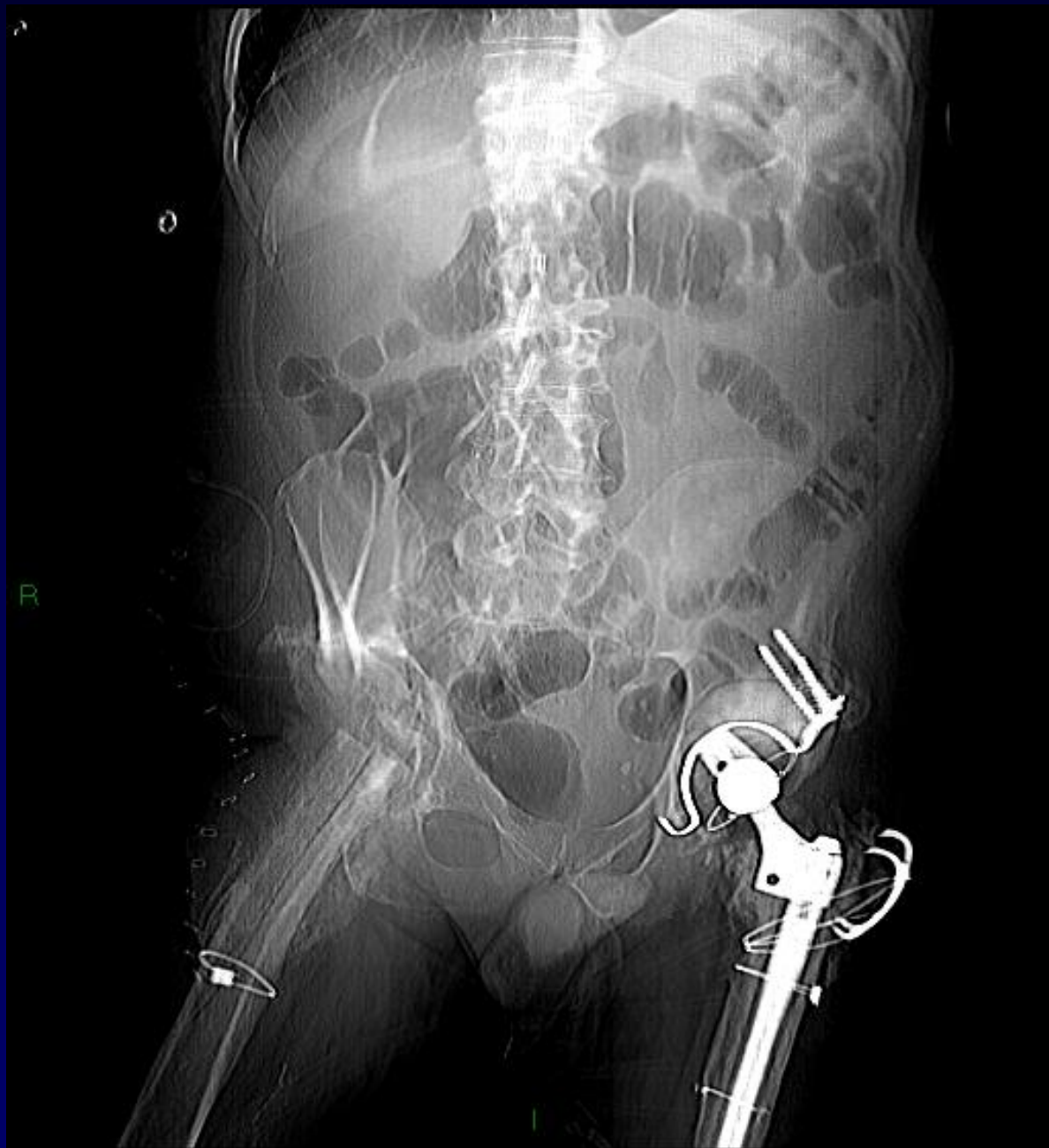

PICC
Brachial D



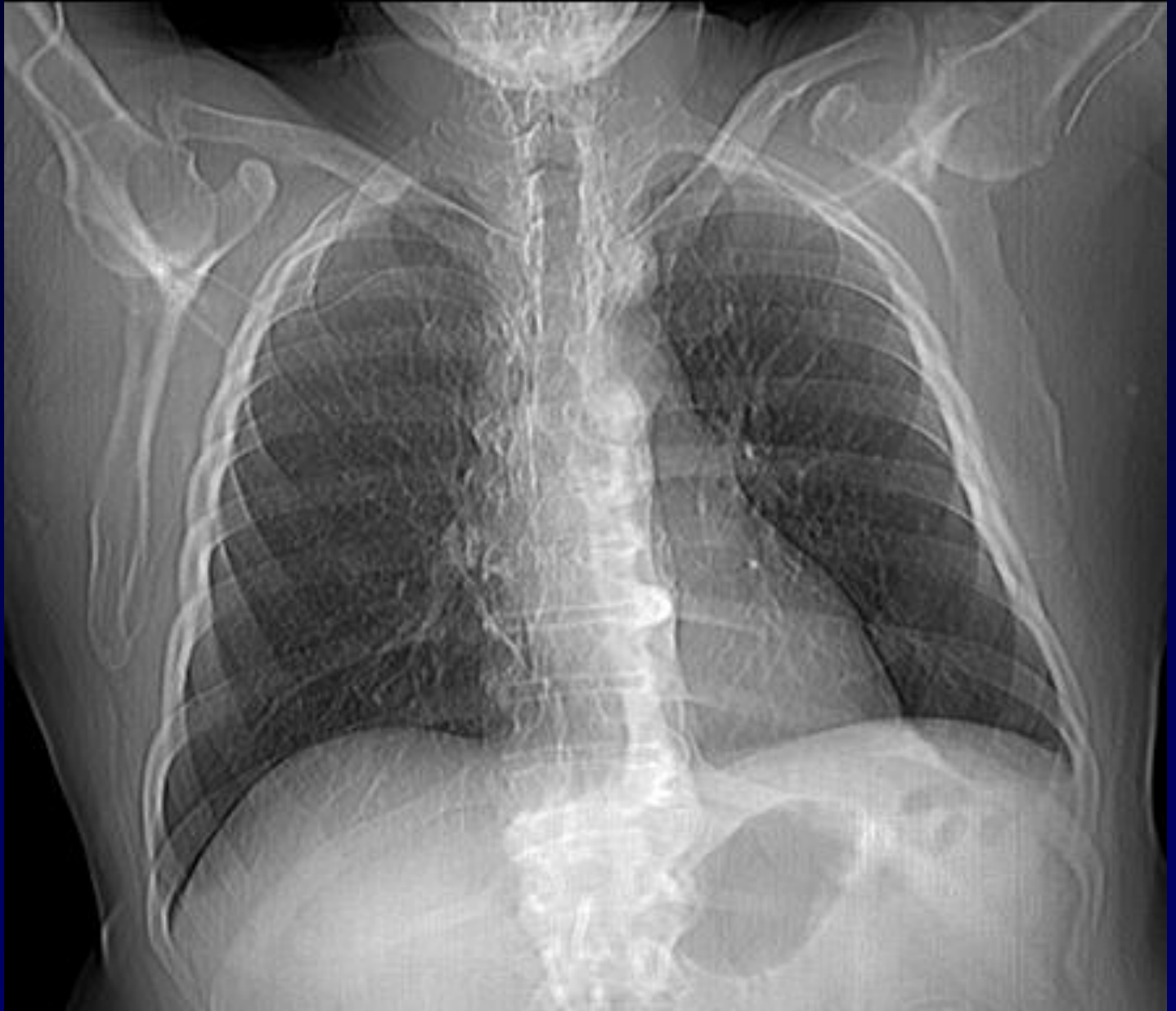

Dysfonctionnement du PICC

Patient asymptomatique

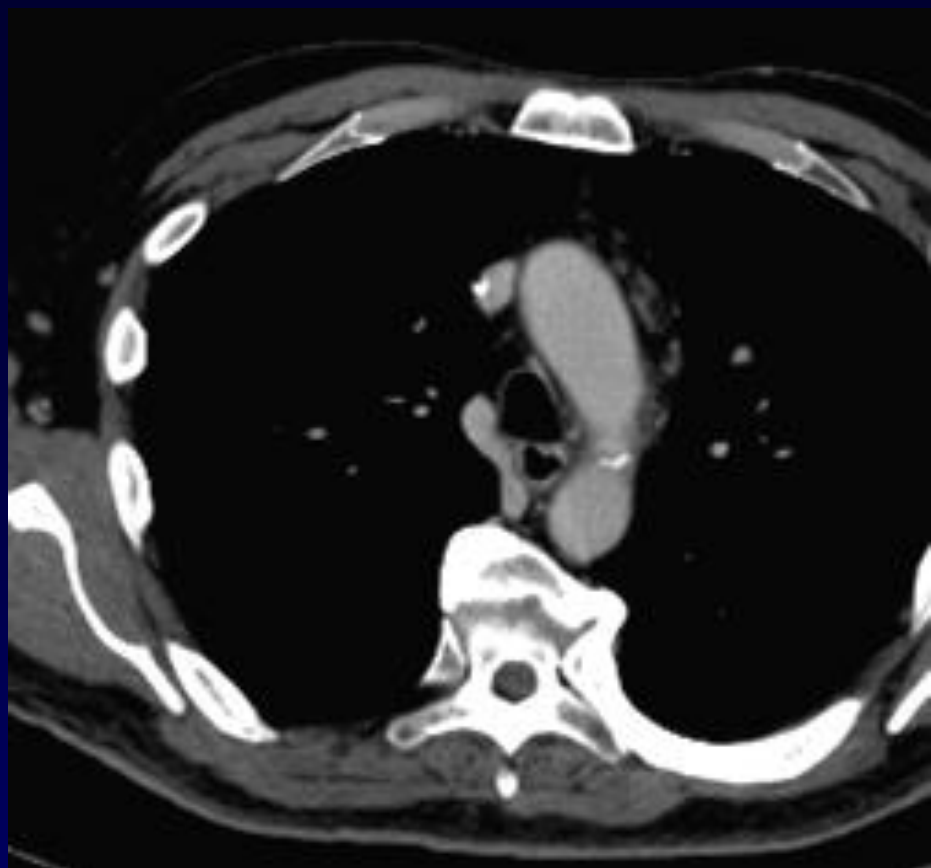

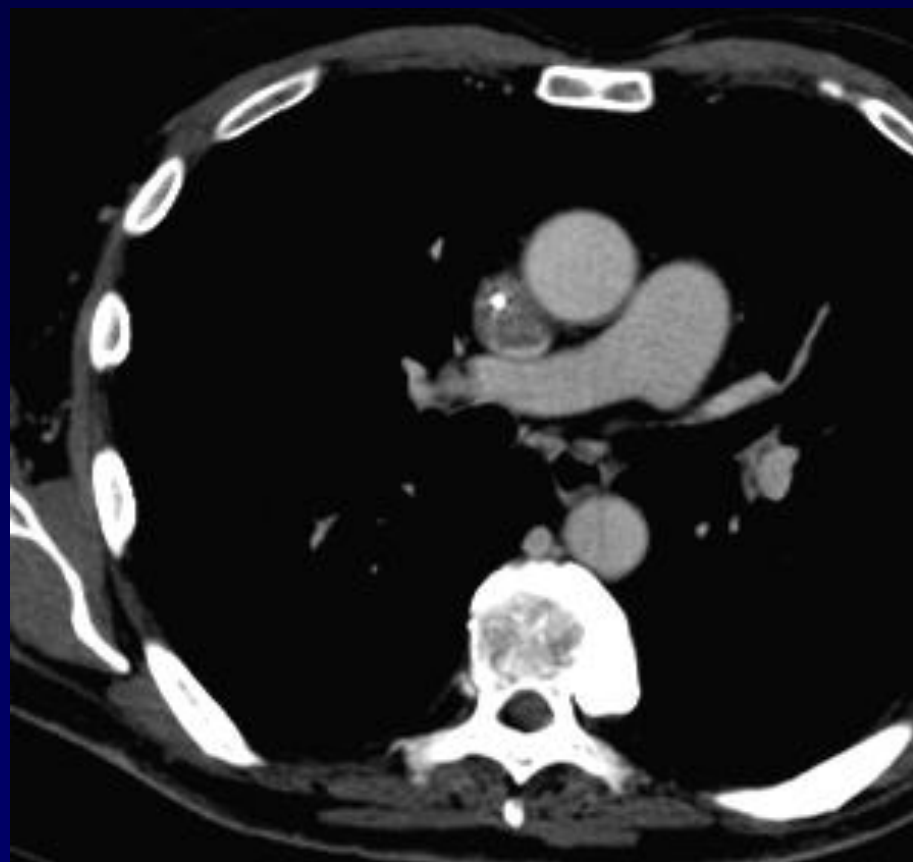

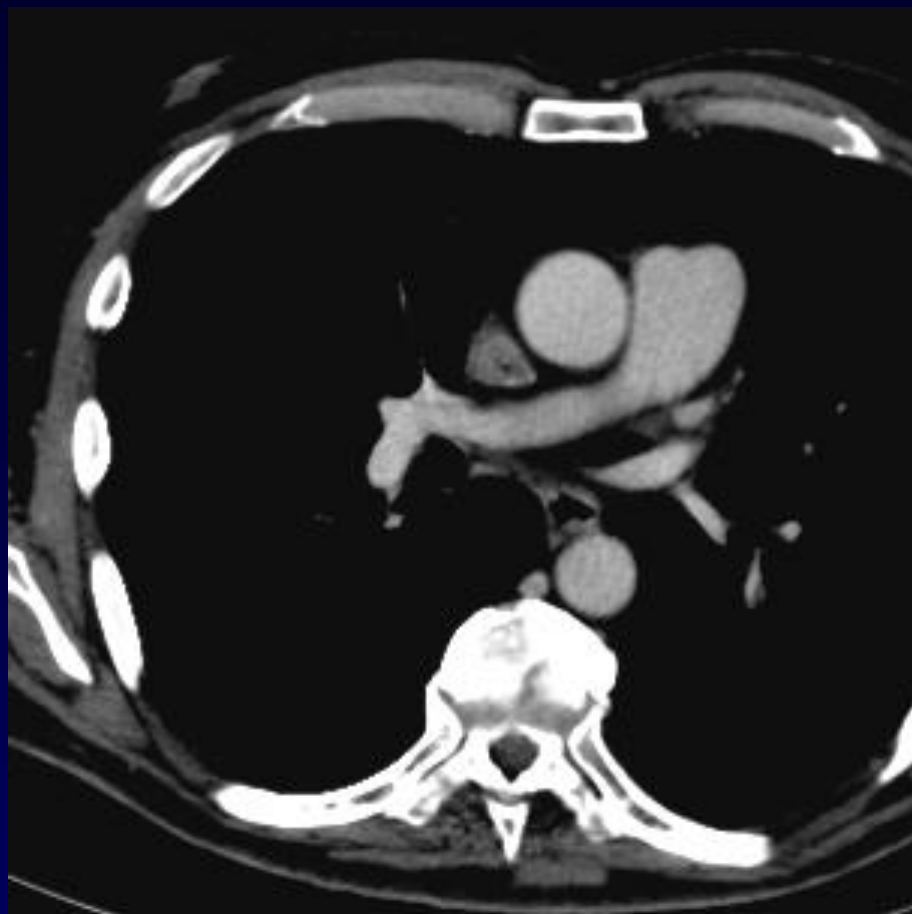

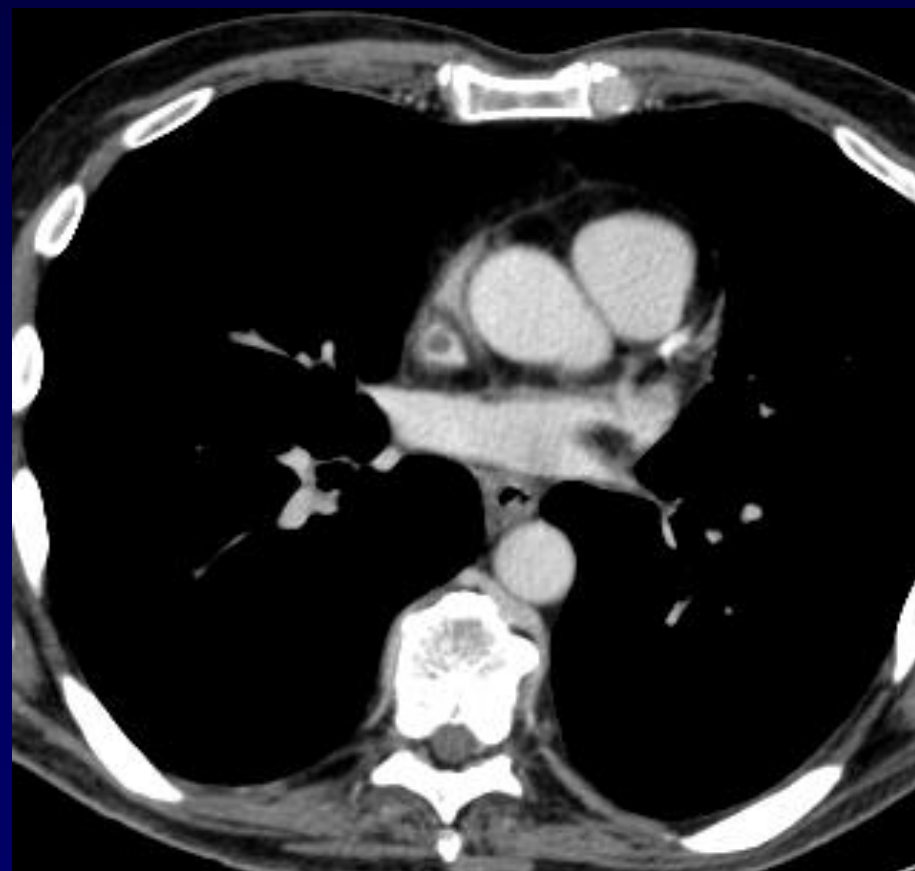

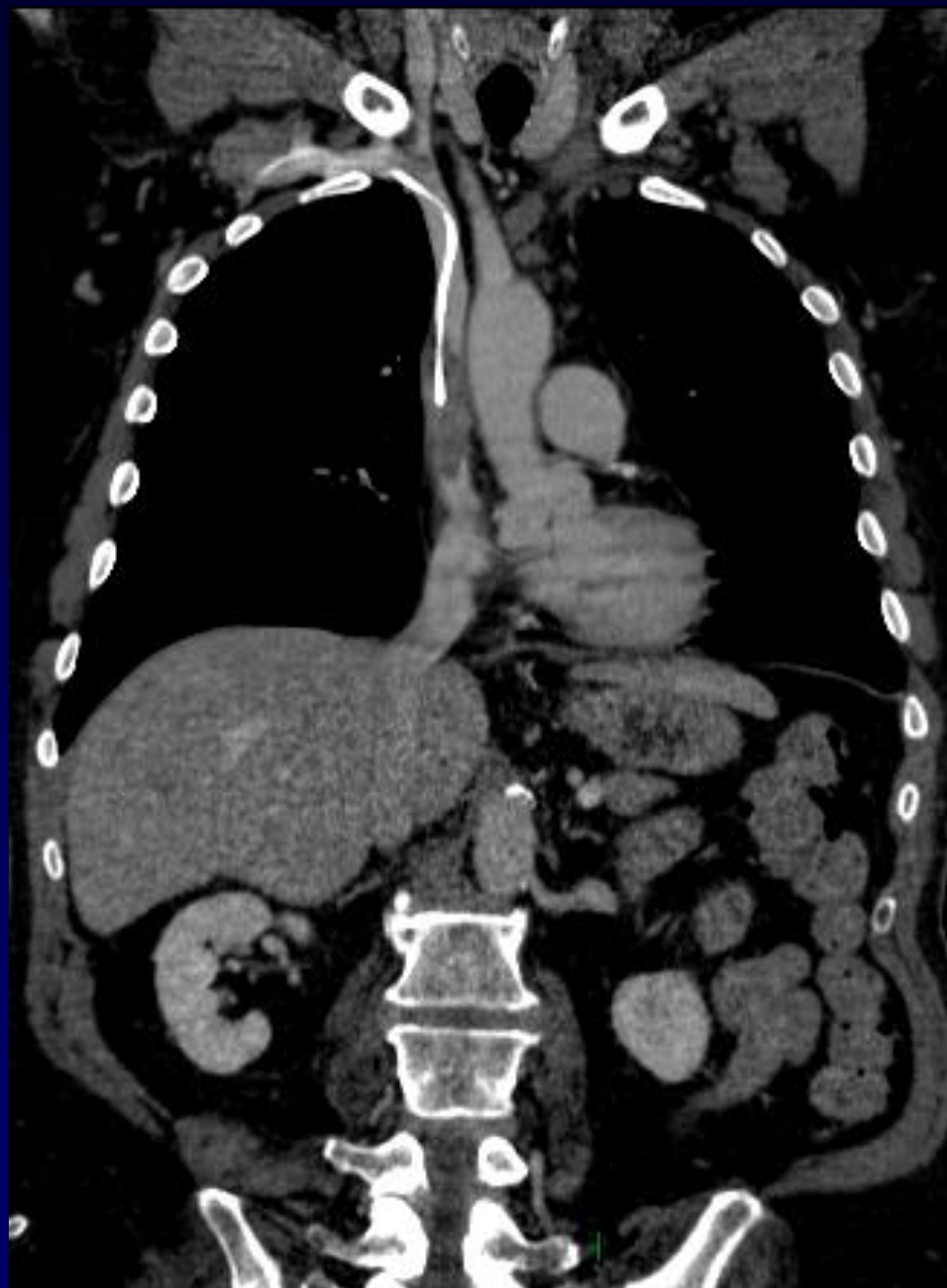

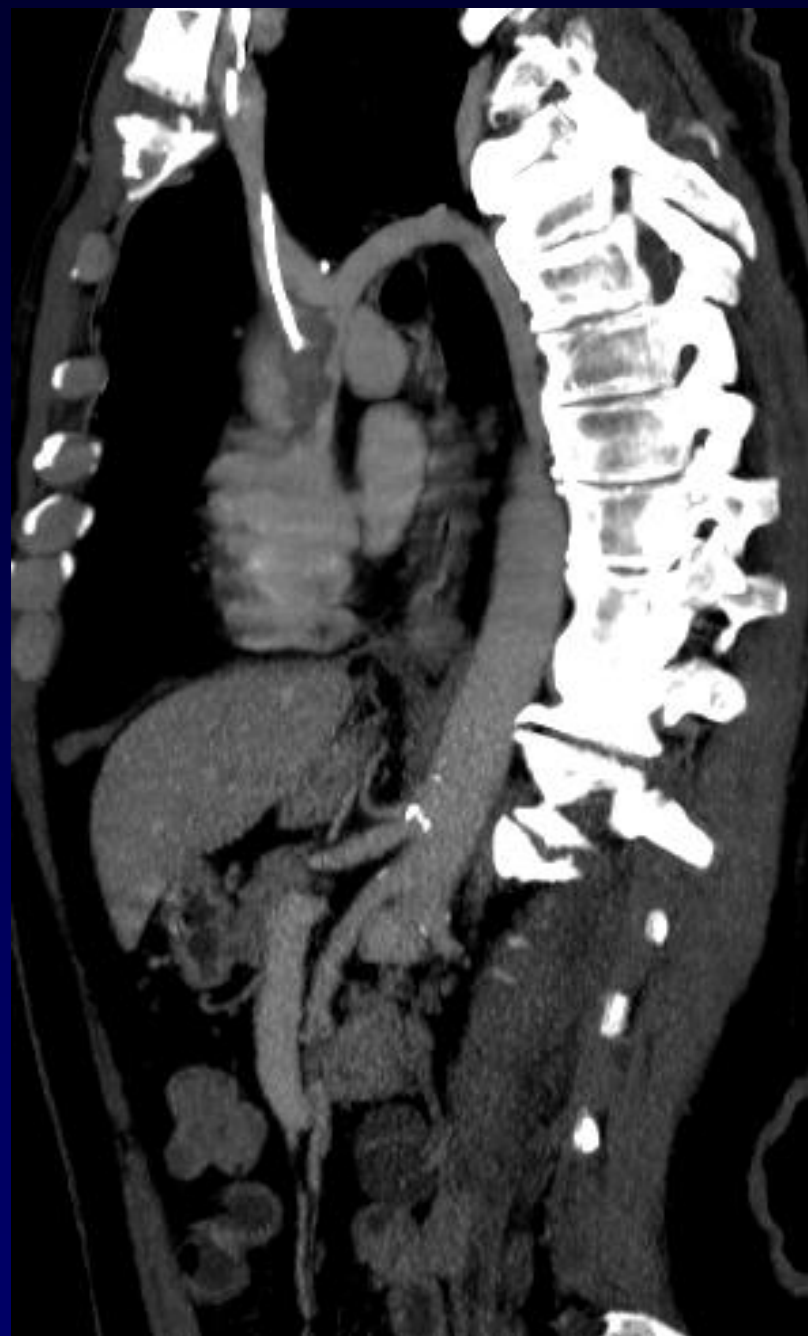

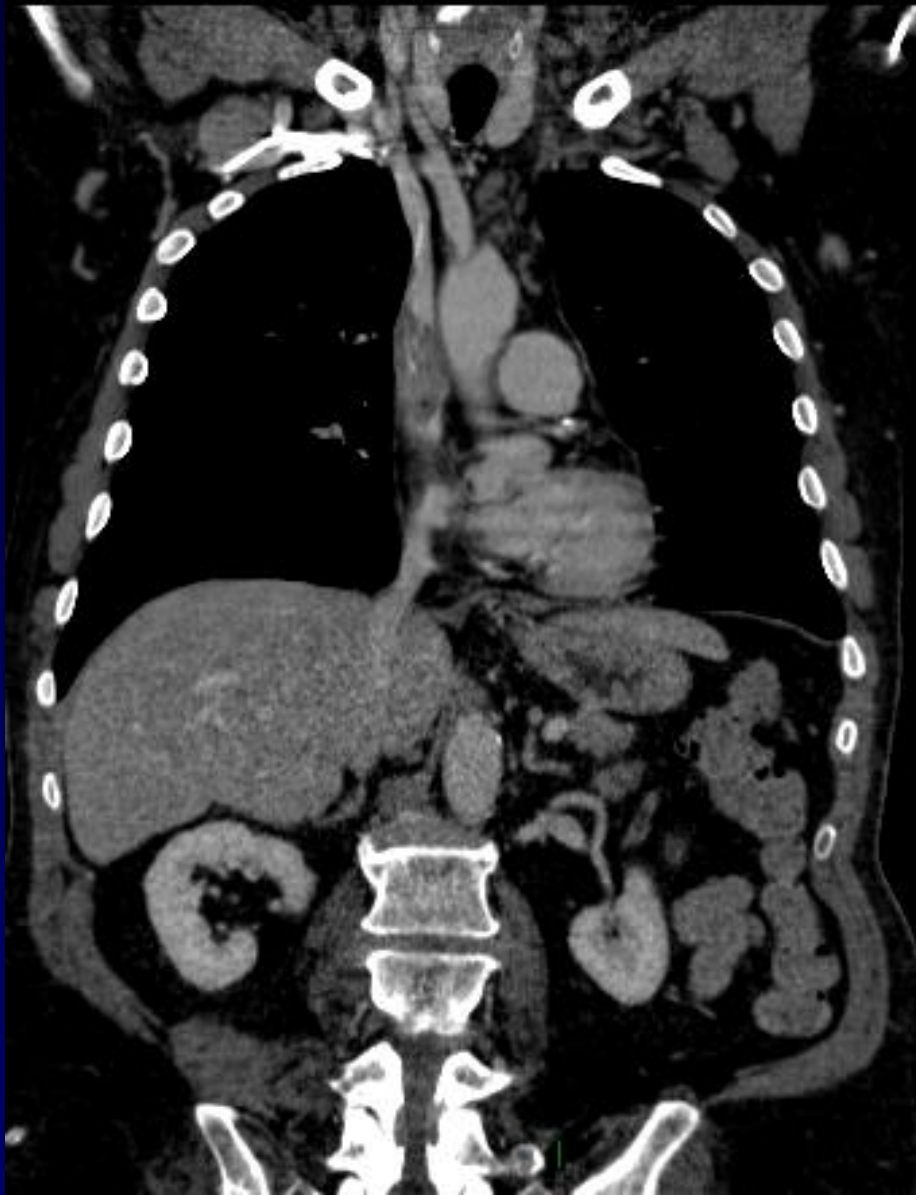

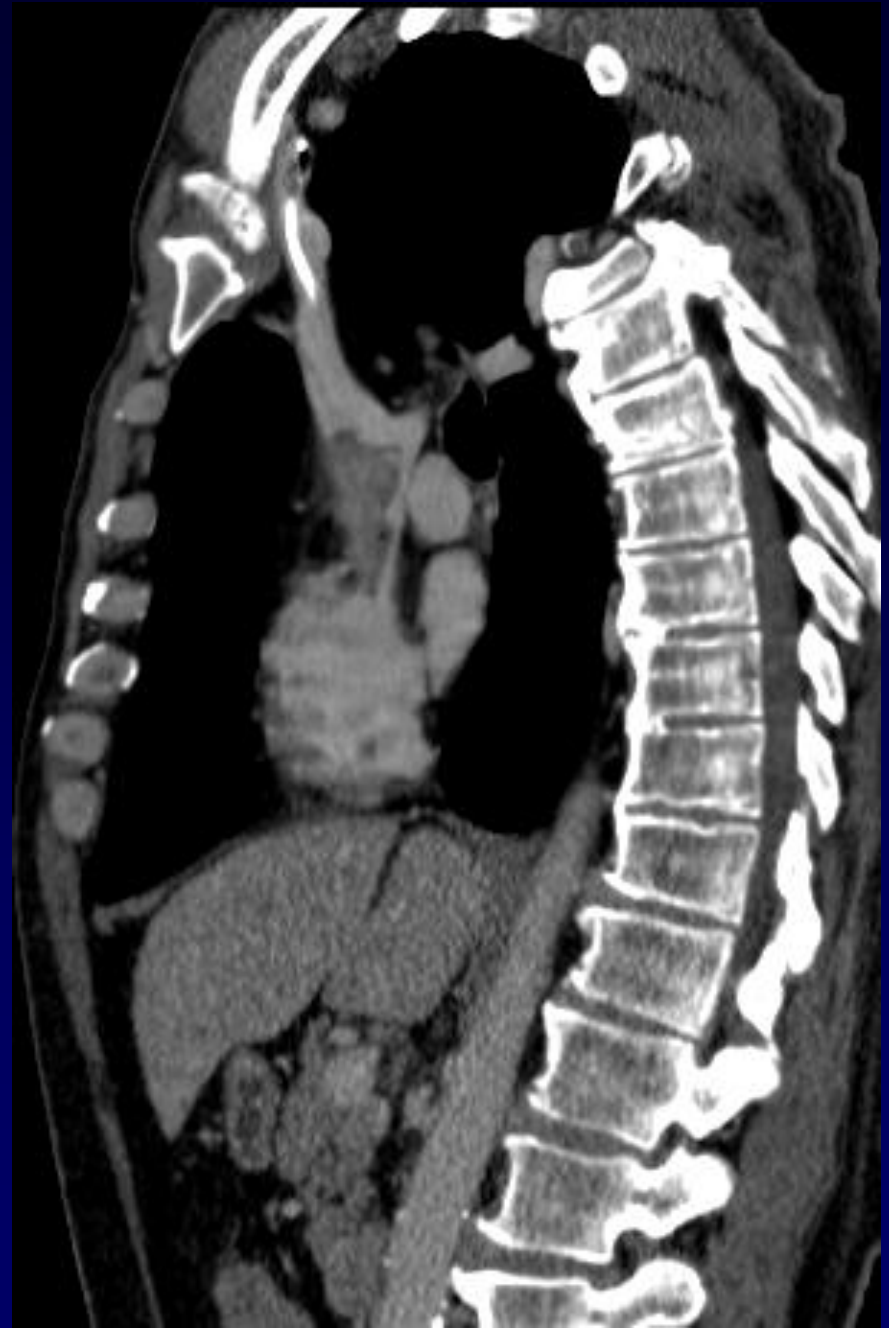

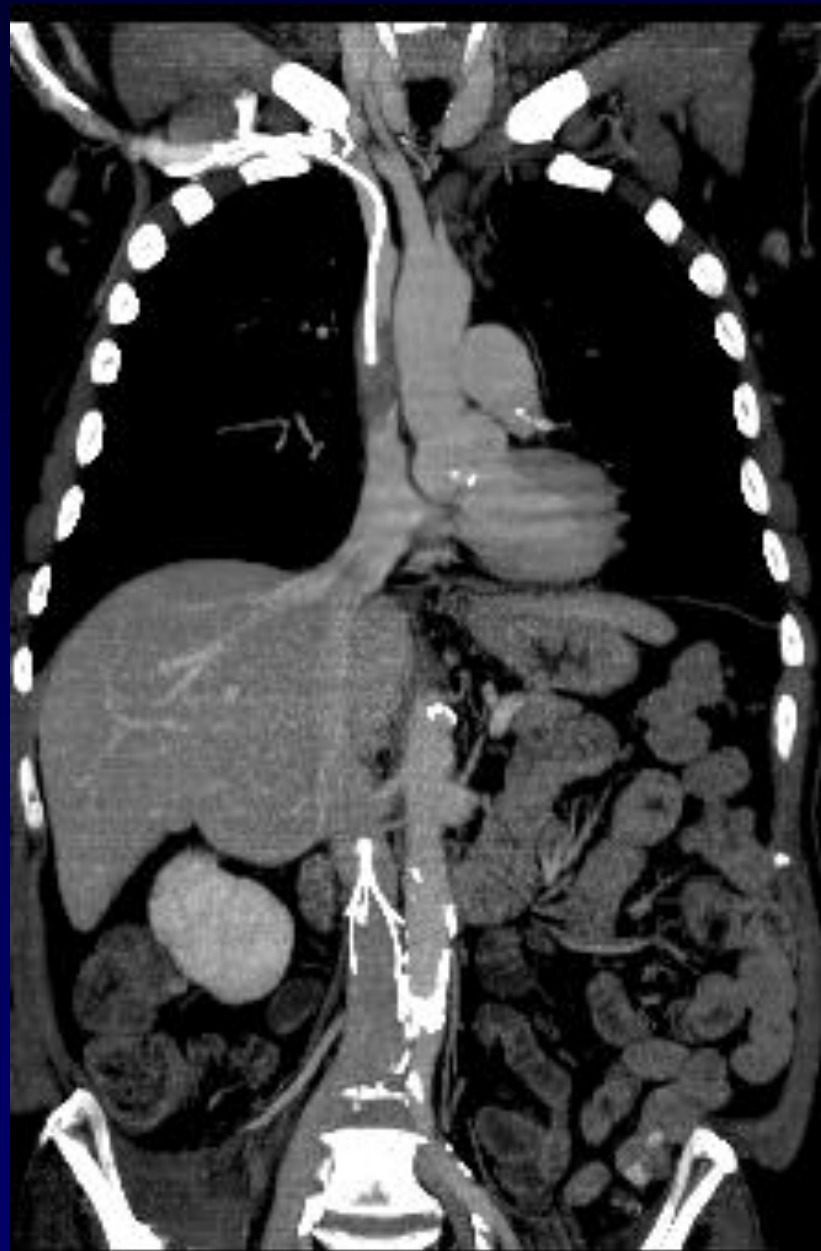

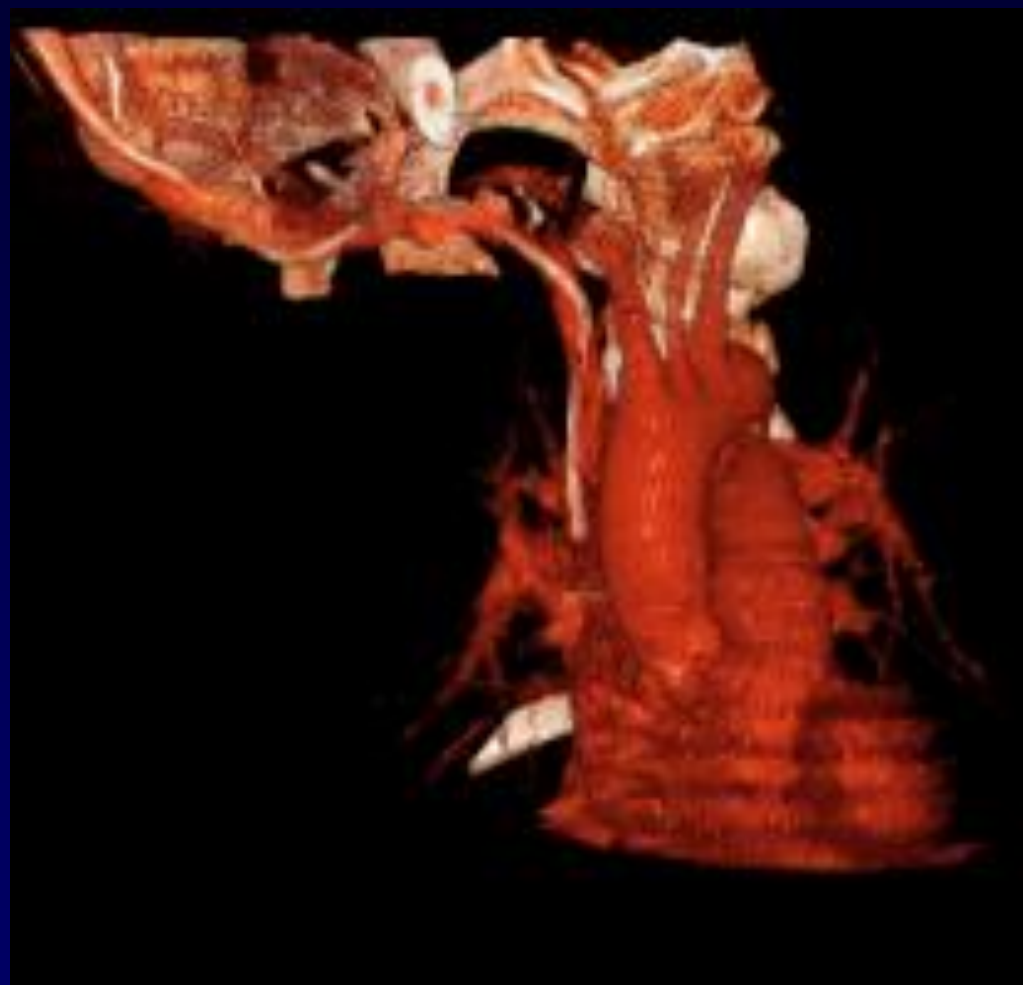

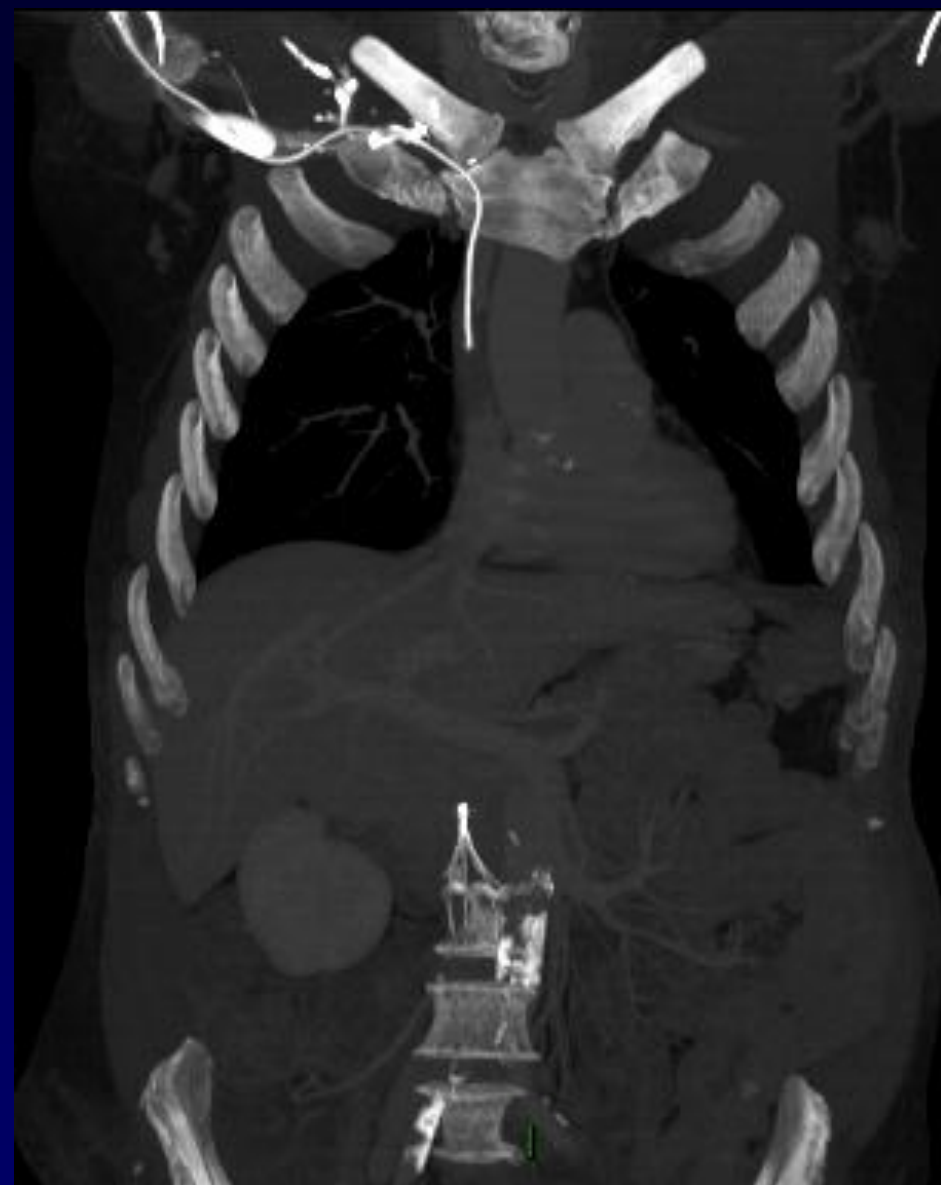

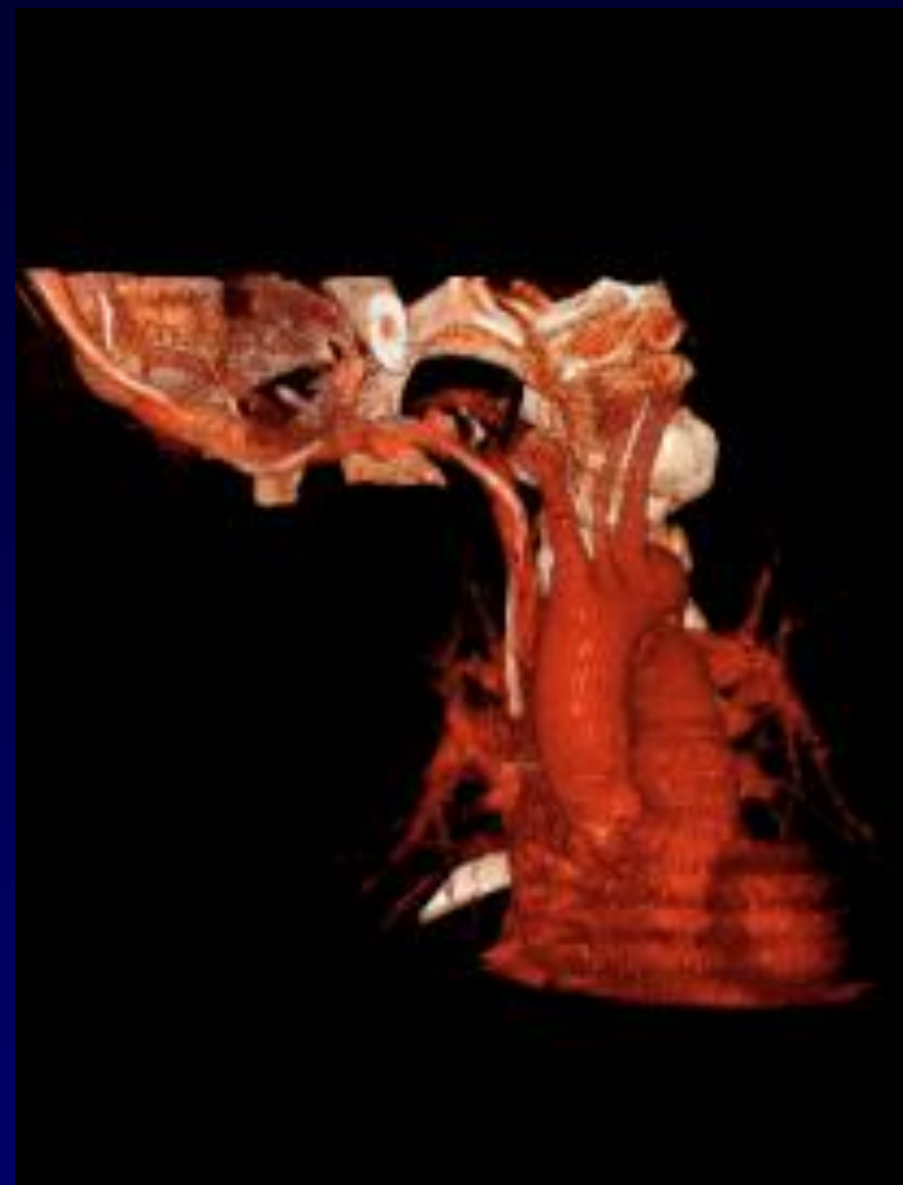

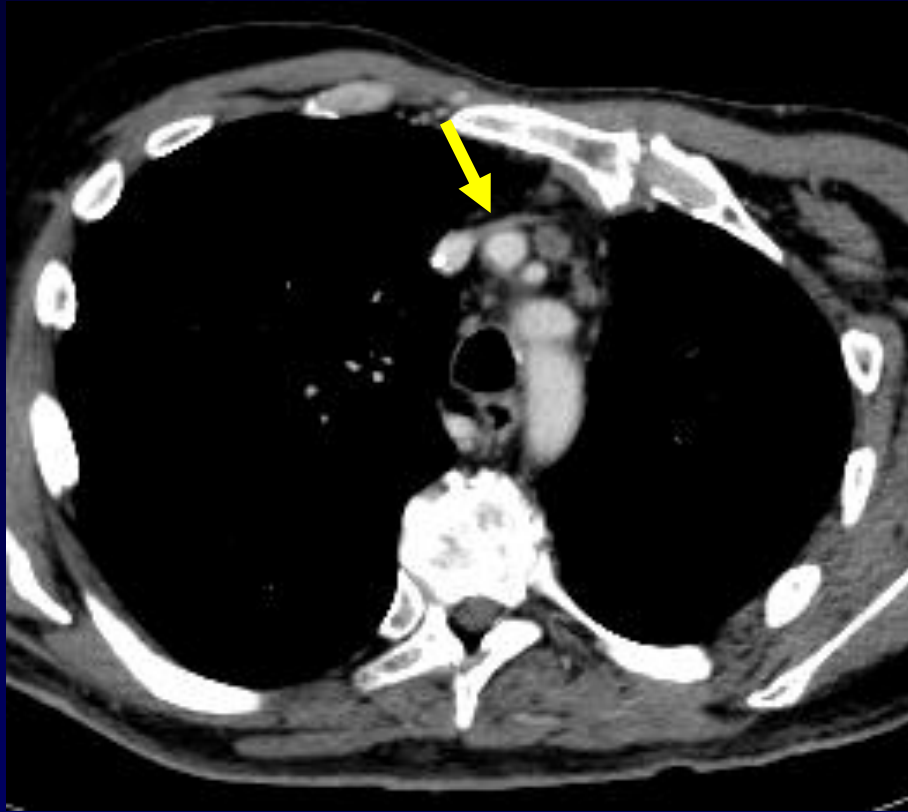

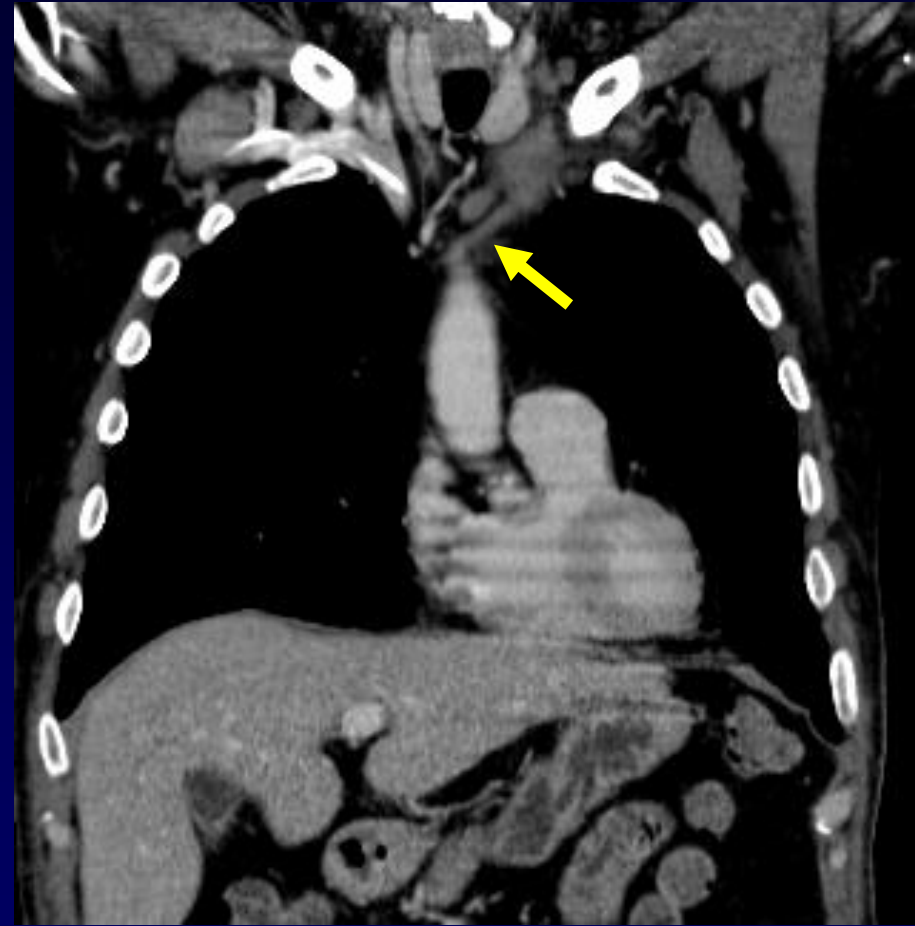

ATCD de MVTE



Diagnostic ?



Diagnostic

Complication de PICC LINE

**Thrombose veineuse cave supérieure
probablement septique**



Traitement

- Anticoagulation
- Poursuite de l'antibiothérapie
par voie veineuse périphérique



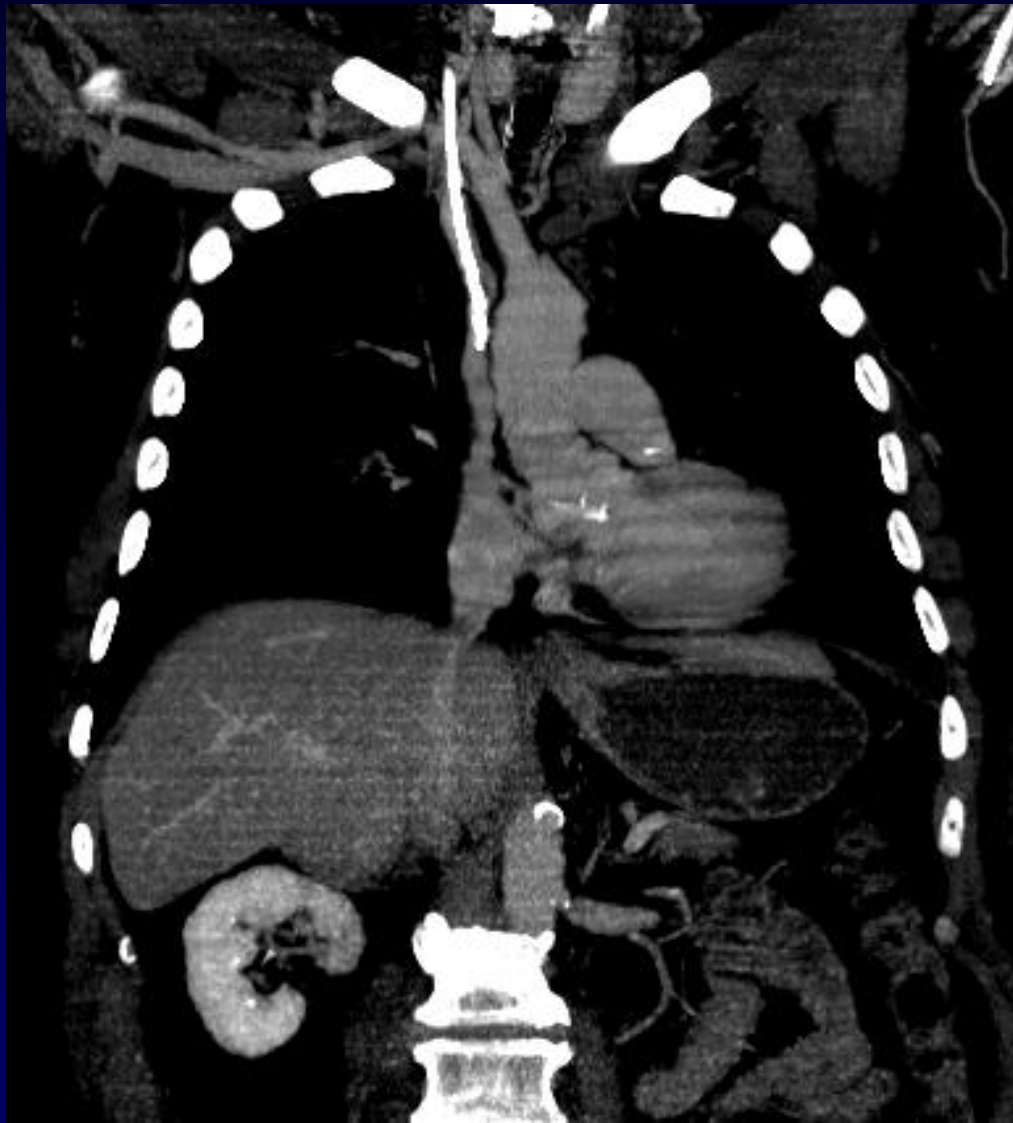

KT central

